

HIP SURVEILLANCE PROGRAM

for Children with Cerebral Palsy

Positioning For AP Pelvis Radiographs For Children with Cerebral Palsy

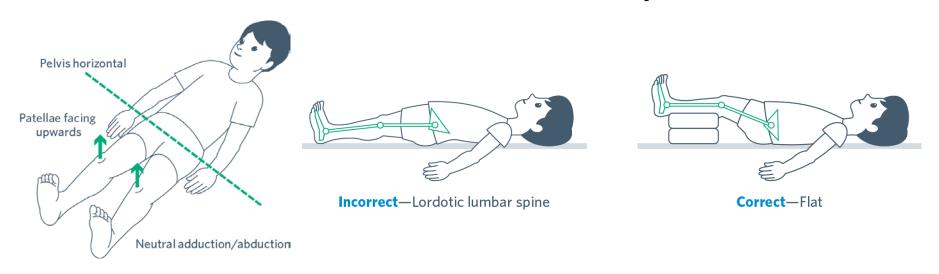

Illustration reproduced with permission and copyright © Bill Reid, The Royal Children's Hospital, Melbourne, AUS.

PLEASE ENSURE THE FOLLOWING:

- 1. Neutral adduction/abduction of the legs
- 2. Patella face upwards
- 3. Neutral pelvic obliquity and flattened lordosis; elevate the legs, if necessary.

For more information, please visit our website at www.childhealthbc.ca/hips, call1-888-300-3088, extension 4099, or email hips@cw.bc.ca.